

KAdermin VET

poudre spray

ANTIBIOTIC-FREE · ABSORBENT · ALL SPECIES



VETERINARY CLINICAL CASE

Rataf — Hunting dog · Aube (10)

Severe lacerated hunting wound Hospitalisation 6 weeks.

Treatment KAdermin VET, 2x/day open-air dressing and pain management (NSAIDs).

D0 · 2 FEB · ADMISSION



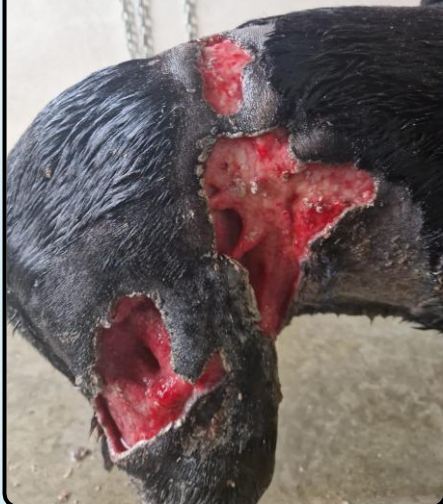

D18 · 20 FEB · GRANULATION



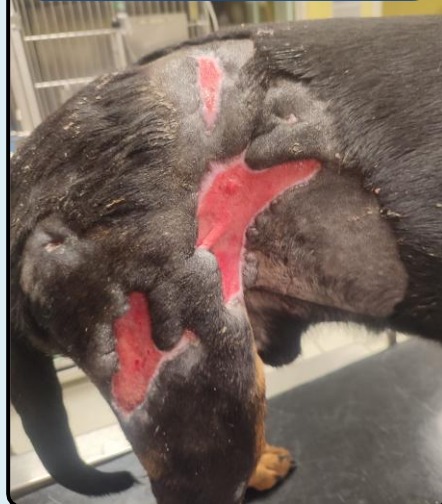

D48 · 20 MAR · CONTRACTION



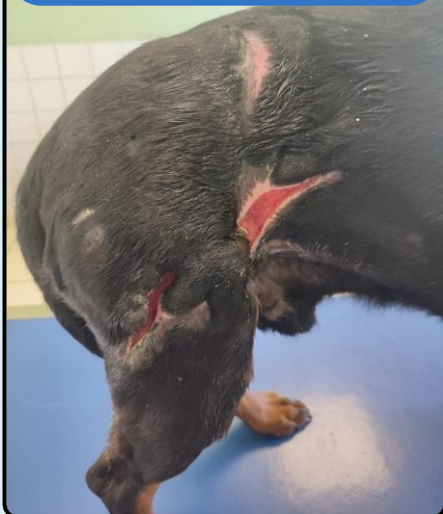

D71 · 13 APR · HEALING*



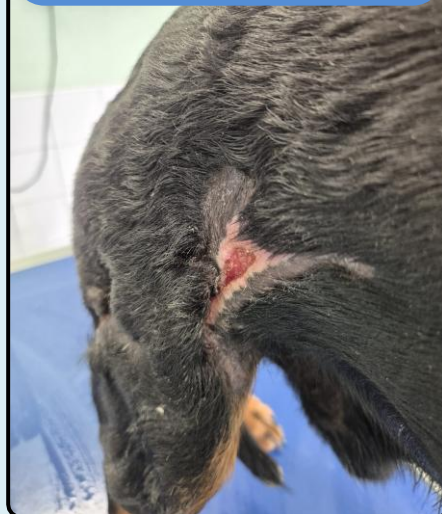

Healing in ~10 weeks



2x/day

*A skin fold required surgical removal in late April